# LIGHT AND SHADOWS

How they affect your facial appearance



"All the diversity, all the charm, all the beauty of life are made up of light and shade."



PRESENTS THE

ILLUMINATION

EXPERIENCE





### LIGHT AND SHADOWS ARE



# Convexities curve out, reflecting light<sup>1</sup>

Note these natural convexities in your facial structure:

- Forehead<sup>2,3</sup>
- Cheekbones<sup>2-4</sup>
- Bridge of the nose<sup>3</sup>
- Lips<sup>3</sup>
- Chin<sup>4</sup>
- Jawline<sup>5</sup>



Our eyes are drawn to highlights, which bring brightness to facial features.





# Concavities curve in, creating shadows<sup>5</sup>

Look for these natural concavities in your facial structure:

- Area under the eyes
- Area just under the cheekbones
- Nasolabial area or parentheses lines (between the nose and mouth)
- Area under the chin

Shadows are just as important as highlights for creating balance in the interplay of light over the face.

# THE RESULT OF CONVEXITIES AND CONCAVITIES

### **Eye-catching facial highlights**

YOUR FOREHEAD: a large, smooth surface with uniform light reflection<sup>1</sup>



- A broad, smooth surface with gentle arc

YOUR CHEEKBONES: the most defining highlight<sup>1,3</sup>



 High and rounded with a subtle S-shaped curve

YOUR LIPS: highlights that attract immediate attention<sup>1</sup>



- A single convex unit your "pout" is enhanced by additional curves like the Cupid's bow

## CHANGES IN FACIAL ANATOMY AFFECT **CONVEXITIES AND CONCAVITIES**

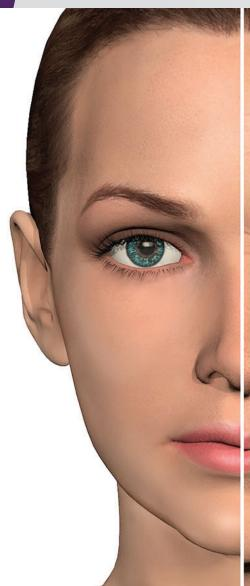

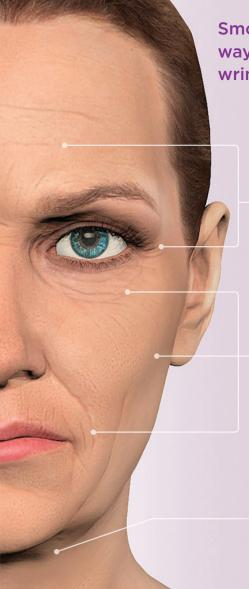

Smooth, even surfaces give way to shadow-trapping wrinkles and loss of highlights<sup>5-8</sup>



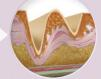

Lines and wrinkles

Loss of fullness and flattened cheeks<sup>2,9,10</sup>

- Accentuate shadows under the eve<sup>2</sup>
- Contribute to shadowtrapping lines around the nose and mouth (nasolabial folds)<sup>2,10</sup>

Fullness under the chin reflects light instead of desired shadow

#### LOOK FOR THE BALANCE OF LIGHT AND SHADOWS AS WE TALK THROUGH YOUR FACIAL ASSESSMENT



References: 1. Hoefflin SM. The Beautiful Face: The First Mathematical Definition, Classification, and *Creation of True Facial Beauty.* Santa Monica, CA: Steven M. Hoefflin, MD; 2002. **2.** Coleman SR, Grover R. The anatomy of the aging face: volume loss and changes in 3-dimensional topography. Aesthet Surg J. 2006;26(suppl 1):4S-9S. 3. Swift A, Remington K. BeautiPHlcation™: a global approach to facial beauty. Clin Plast Surg. 2011;38(3):347-377. 4. Prendergast PM. Anatomy of the face and neck. In: Shiffman MA, Di Giuseppe A, eds. Cosmetic Surgery: Art and Techniques. New York, NY: Springer-Verlag; 2013:29-45.

5. Lam SM, Glasgold R, Glasgold M. Analysis of facial aesthetics as applied to injectables. Plast Reconstr Surg. Lam SM, Glasgold R, Glasgold M. Analysis of facial aesthetics as applied to injectables. *Plast Reconstr Sur* 2015;136(5 suppl):11S-21S.
 Mendelson B, Wong CH. Changes in the facial skeleton with aging: implications and clinical applications in facial rejuvenation. *Aesthetic Plast Surg*. 2012;36(4):753-760.
 Glasgold R, Volumetric rejuvenation of the periorbital region. *Facial Plast Surg*. 2010;26(3):252-259.
 Alghoul M, Codner MA. Retaining ligaments of the face: review of anatomy and clinical applications. *Aesthet Surg* J. 2013;33(6):769-782.
 Kahn DM, Shaw RB. Overview of current thoughts on facial volume and aging. *Facial Plast Surg*. 2010;26(5):350-355.
 Friedman O. Changes associated with the aging face. *Facial Plast Surg Clin North Am*. 2005;13(3):371-380.

